Assessing the in vivo effects of Aloysia citrodora extract: data from K14-HPV16 transgenic mice

Medeiros-Fonseca B^{1,2}, Vala H*1.3.4, Vasconcelos-Nóbrega C^{1,3}, Faustino-Rocha A^{1,5,6}, Medeiros R², Bastos MMSM^{7,8} da Costa RG^{1,2,7,8,9} and Oliveira PA¹



BACKGROUND

Aloysia citrodora is used in folk medicine in the preparation of infusions due to its antispasmodic, digestive, sedative, and antipyretic properties. It also has antioxidant and antimicrobial properties.

PURPOSE OF THE EXPERIMENTAL

The present study evaluated the in vivo efficacy of aqueous extract (AE) of Aloysia citrodora in K14-HPV16 transgenic mice which HPV16 early genomic region and hence develop multiple-step epithelial neoplasia

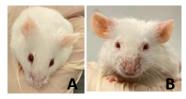

Figure 1. Appearance of wildtype (A) and K14-HPV16 (B) mice.

METHODS

Thirty wildtype (WT) or K14-HPV16 (figure 1) female mice were divided into six groups (G) (n=5): G1 (WT, control), G2 (HPV, control), G3 (WT, 0.013a/mL), G4 (HPV, 0.006a/mL), G5 (HPV, 0.008g/mL), G6 (HPV, 0.013g/mL). AE was prepared and provided in drinking water every 48 h; the experiment lasted 28 days. Body weight, food and water consumption and humane endpoints were recorded weekly. At necropsy, chest and ear skin was collected and processed for histological analysis (figure 2).

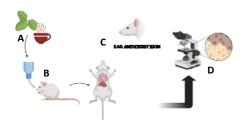

Figure 2. Summary of the experimental design. Extract (A), administration in drinking water (B), samples collection (C), and histological analysis (D).

Rmall invasive carr

G4 G5 G8

RESULTS

The mean body weight of all animals increased throughout the experiment (p<0.05). Food and water intake were slightly higher in the HPV groups. The humane endpoints score was different between G2 and G4, and G4 and G5 (p<0.05) (table 1). The skin lesions in K14-HPV16 mice comprised hyperplasia, dysplasia, benign tumours (papillomas) and malignant tumours (carcinomas), with the worst lesions registered on the ear pavilion in G2, followed by G5 (p<0.05). The highest dose group (G6) showed a lower number of malignant tumours (p<0.05) (figure 3-5).

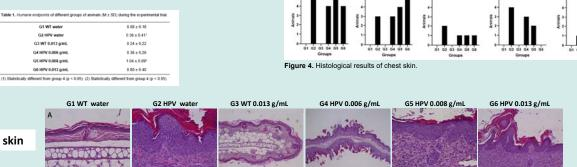

Figure 3. Histological results of ear skin.

Figure 5. Representative images of the skin lesions observed in mices under study (H&E staining). Ear skin (A) and chest skin (B). Ear skin in (G1) normal, (G2) carcinoma invasive, (G3) normal, (G4) papillomatosis, (G5) carcinoma *in situ*, (G6) papilloma. Chest skin, in (G1) normal, (G2) carcinoma *in situ*, (G3) normal, (G4) papillomatosis, (G5)

CONCLUSION

(1) Statistically

Ear skin

Chest skin

The results suggest that AE is safe for the studied animals, showing a dose-dependent trend towards

0

ACKNOWLEDGMENTS

lesion improvement. As AE is a natural product, the authors believe that further studies including higher doses are now warranted.

BMF is supported by FCT through grant number 2020.07675.BD. This work is supported by National Funds from FCT under the projects UIDB/04033/2020 and UIDB/00681/2020 (CERNAS9.